

Mixed-type Castleman Disease Can Mimic IgG4-Related Disease

Jian HU , Jie PENG 

Department of Hematology, Xiangya Hospital of Central South University, Changsha, Hunan, China

Immunoglobulin G4 (IgG4)-related disease is an autoimmune disease with increased serum IgG4 concentrations (≥ 135 mg/dL). Histopathologic examination shows marked plasmacyte infiltration with IgG4+/IgG+ plasma cells $>40\%$.¹ Castleman disease is a rare lymphoproliferative disease presenting with lymphadenopathy, hepatosplenomegaly, hyperglobulinemia and anemia. It can be pathologically classified into three types: hyaline-vascular, plasma cell, and mixed.² Meanwhile, Castleman disease can also present elevated IgG4 level³ and mimic IgG4-related disease. Here, we report a case of mixed type Castleman disease initially misdiagnosed as IgG4-related disease.

A 47-year-old man had fatigue for more than two years without palpable superficial lymph nodes or hepatosplenomegaly. Lab results showed anemia (Hemoglobin 7.1 mg/dL), polyclonal hyperglobulinemia (85.1 g/L, IgG 72.10 g/L, immunoglobulin A [IgA] 5,130.00 mg/L with negative blood immune fixation electrophoresis and urinary Bence-Jones protein) and elevated plasma IgG4 level (>3.56 g/L). Computed tomography (CT) showed enlarged lymph nodes in the retroperitoneum with obvious enhancement on contrast. The lesion was surrounded by blood vessels and had punctate calcifications (Figure 1, a, b). Puncture biopsy of a lymph node showed massive infiltration of mature plasma cells with CD38(+), CD138(+),

Kappa(+), Lambda(+), IgG(+) and IgG4(+), with IgG4+/IgG+ plasma cells $>40\%$ (Figure 1c-e). The patient was diagnosed with IgG4-related disease and administered oral prednisone, but

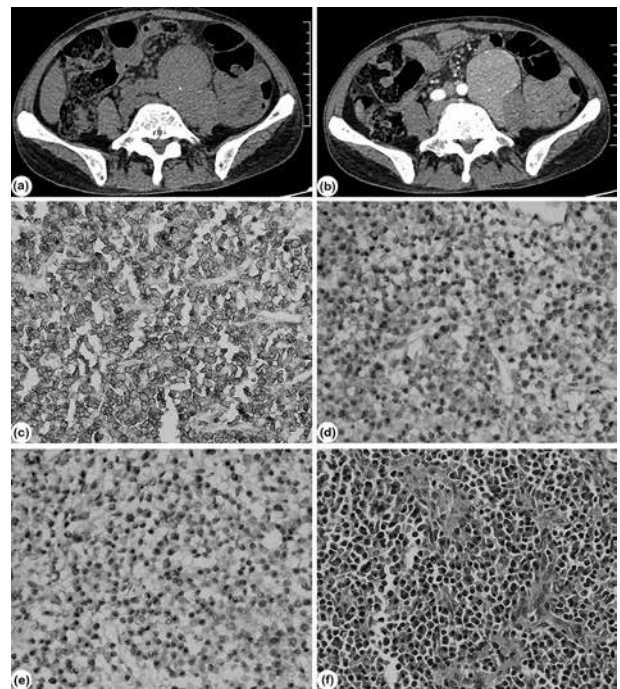

Figure 1. (a) Punctate calcification in the lymph nodes. (b) Blood vessels in the rim of the lesion and the computed tomography value increased. (c) Infiltration of CD38(+) plasma cells. (d-e) IgG4+/IgG+ plasma cells $>40\%$. (f) Tubular thickened vascular walls (H-E $\times 10\times 40$). IgG: Immunoglobulin G.

Received: February 12, 2018 Accepted: February 24, 2018 Published online: March 23, 2018

Correspondence: Jie Peng, MD. Department of Hematology, Xiangya Hospital of Central South University, 410008 Changsha, Hunan, China. Tel: +86-0731-89753730 e-mail: jiepengxy@163.com

Citation:

Hu J, Peng J. Mixed-type Castleman disease can mimic IgG4-related disease. Arch Rheumatol 2018;33(4):496-497.

lymph node enlargement persisted. Laparoscopic resection was then performed. Pathological examination showed an intact lymph node structure. Tubular thickened vascular walls were seen among numerous mature plasma cells, with IgG (+), IgG4 (+), and IgG4+/IgG+ plasma cells <40% (Figure 1f). The patient was finally diagnosed with Castleman disease, mixed type. Oral prednisone was tapered gradually within three months. The patient returned to our clinic with a normal immunoglobulin level and no enlarged lymph nodes two years later.

This patient had abdominal masses, elevated plasma IgG4 level, obvious plasmacyte infiltration with IgG4+/IgG+ plasma cells >40%; all of these met the diagnostic criteria for IgG4-related disease,¹ which was the initial diagnosis. However, CT scan, pathology, and reaction to treatment led us to suspect the diagnosis. Lesions of Castleman disease with hyaline-vascular or mixed type are significantly enhanced in CT scans due to profuse capillaries in the lesions or arteries around them; however, calcification is rare, about 5%.^{4,5} Plasmacyte infiltration with IgG4+/IgG+ plasma cells >40% can be seen both in IgG4-related disease and Castleman disease. The resected lymph nodes showed massive infiltration by mature plasma cells and tubular vessels in the follicles, both signs of Castleman disease, mixed type.² At this time, IgG4+/IgG+ plasma cells <40% may be affected by the use of glucocorticoids. Most patients with IgG4-related disease respond well and swiftly to glucocorticoids, at least partially^{1,6} while a complete resection of the lesion of unicentric Castleman disease can cure all patients, regardless of histologic subtype.⁷ This patient recovered completely after total resection of the enlarged abdominal lymph nodes.

Elevated IgG4 levels are reported in numerous malignancies, such as melanoma, renal cell carcinoma, lymphoma, and Castleman disease.^{3,8-10} Thus, even if a patient meets the diagnostic criteria for IgG4-related disease, we should suspect a malignant disease and monitor regularly. In particular, hematologic malignant tumors should be suspected if the lymph nodes are the only involved organ.

Declaration of conflicting interests

The authors declared no conflicts of interest with respect to the authorship and/or publication of this article.

Funding

The authors received no financial support for the research and/or authorship of this article.

REFERENCES

1. Khosroshahi A, Wallace ZS, Crowe JL, Akamizu T, Azumi A, Carruthers MN, et al. International Consensus Guidance Statement on the Management and Treatment of IgG4-Related Disease. *Arthritis Rheumatol* 2015;67:1688-99.
2. Keller AR, Hochholzer L, Castleman B. Hyaline-vascular and plasma-cell types of giant lymph node hyperplasia of the mediastinum and other locations. *Cancer* 1972;29:670-83.
3. Zoshima T, Yamada K, Hara S, Mizushima I, Yamagishi M, Harada K, et al. Multicentric castleman disease with tubulointerstitial nephritis mimicking IgG4-related disease: Two case reports. *Am J Surg Pathol* 2016;40:495-501.
4. Zhou LP, Zhang B, Peng WJ, Yang WT, Guan YB, Zhou KR. Imaging findings of Castleman disease of the abdomen and pelvis. *Abdom Imaging* 2008;33:482-8.
5. McAdams HP, Rosado-de-Christenson M, Fishback NF, Templeton PA. Castleman disease of the thorax: radiologic features with clinical and histopathologic correlation. *Radiology* 1998;209:221-8.
6. Khosroshahi A, Stone JH. Treatment approaches to IgG4-related systemic disease. *Curr Opin Rheumatol* 2011;23:67-71.
7. Bowne WB, Lewis JJ, Filippa DA, Niesvizky R, Brooks AD, Burt ME, et al. The management of unicentric and multicentric Castleman's disease: a report of 16 cases and a review of the literature. *Cancer* 1999;85:706-17.
8. Watanabe R, Yasuno T, Hisano S, Sasatomi Y, Nakashima H. Distinct cytokine mRNA expression pattern in immunoglobulin G4-related kidney disease associated with renal cell carcinoma. *Clin Kidney J* 2014;7:269-74.
9. Ohno K, Sato Y, Ohshima K, Takata K, Miyata-Takata T, Takeuchi M, et al. A subset of ocular adnexal marginal zone lymphomas may arise in association with IgG4-related disease. *Sci Rep* 2015;5:13539.
10. Ogoshi T, Kido T, Yatera K, Oda K, Kawanami T, Ishimoto H, et al. Assessment of pathologically diagnosed patients with Castleman's disease associated with diffuse parenchymal lung involvement using the diagnostic criteria for IgG4-related disease. *Lung* 2013;191:575-83.