LETTER TO THE EDITOR

An Unusual Case of Giant Cell Arteritis With Monoarthritis and Orchitis at Presentation

Abhishek PATIL,¹ Sundeep UPADHYAYA,¹ Vikas KASHYAP,² Rakesh KUMAR,³ Neha MISHRA⁴

¹Department of Rheumatology, Indraprastha Apollo Hospitals, Delhi, India ²Department of Pathology, Indraprastha Apollo Hospitals, Delhi, India ³Department of Internal Medicine, Indraprastha Apollo Hospitals, Delhi, India ⁴Department of Internal Medicine, Ucms & Gtb Hospital, Delhi, India

Giant cell arteritis (GCA) is a chronic medium and large vessel granulomatous vasculitis with a predilection for involvement of extracranial branches of carotid arteries, usually seen at the age of 70-80 years. Typical presenting features include new onset headache, ocular symptoms, with palpable and tender temporal artery. In this article, we report a male patient of GCA with right ankle arthritis and orchitis.

A 56-year-old male patient presented with high grade fever and headache for a month associated with proximal myalgias, right ankle synovitis, and bilateral orchitis. His general examination was remarkable for the thickened right superficial temporal artery with scalp tenderness. Lab tests revealed an erythrocyte sedimentation rate of 112 mm/at the end of first hour, a C-reactive protein level of 396.3 (<5) mg/L, normal liver and kidney functions, and an unremarkable urine microscopy. His antinuclear antibodies, cytoplasmic-anti-neutrophil cytoplasmic antibodies. perinuclear-antineutrophil cytoplasmic antibodies, and hepatitis serology were all negative. Ultrasound Doppler of the testes revealed increased vascularity suggestive of orchitis and funiculitis in both testes. Computed tomography angiography of thoracic and abdominal vessels revealed

no evidence of vessel aneurysms or stenosis (Figure 1). The temporal artery biopsy (TAB) revealed dense mixed inflammatory infiltrate

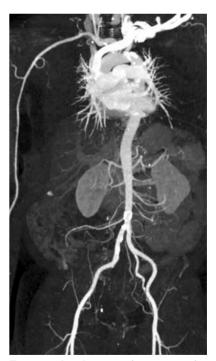

Figure 1. Computed tomography angiography of thoracic and abdominal vessels.

GCA With Arthritis and Orchitis 269

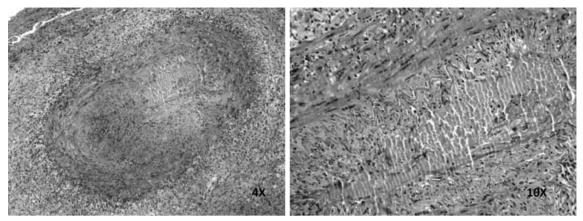

Figure 2. Temporal artery biopsy revealing panarteritis with dense mixed inflammatory infiltrate, disrupting external and internal elastic lamina (H-E \times 4 and H-E \times 10).

consisting predominantly of lymphocytes and histiocytes involving the tunica adventitia, and the media with an extension into the intima and near complete destruction of external elastic lamina and focal disruption of internal elastic lamina (Figure 2). There was no fibrinoid necrosis, leukocytoclasia or giant cells in the examined biopsy specimen. Patient was then treated with pulse intravenous methylprednisolone followed by oral steroids and methotrexate. Resolution of symptoms was noted over four weeks. Currently, after six months of follow-up, the patient is stable and on weekly subcutaneous methotrexate 20 mg along with prednisolone five mg/day. A written informed consent was obtained from the patient.

Narváez et al.² found peripheral arthritis in eight of their 73 patients (11%) with GCA, which was typically peripheral, distal, asymmetric, nonerosive, and temporary. Orchitis and epididymitis have been reported previously as the sole urological manifestations of GCA.3 When the disease has atypical presentation, histological analysis of TAB biopsy specimen plays a key role in distinguishing GCA from non-GCA arteritides.4 The TAB in our patient revealed panarteritis with a predominant lymphocytic and histiocytic infiltrate, which is consistent with the histological pattern of GCA.5 Absence of significant leukocytoclasis, neutrophil/eosinophil infiltrate and fibrinoid necrosis argues against the alternative etiology such as polyarteritis nodosa and anti-neutrophil cytoplasmic antibodies vasculitis in our patient. Although giant cells were not visualized in the observed biopsy

specimen, they are typically observed in only about half of the biopsy positive patients with GCA and are not mandatory for diagnosis.⁶

In conclusion, GCA can be a great mimicker with varied clinical presentations. While atypical clinical manifestations like arthritis and orchitis may suggest an alternative clinical condition, TAB can establish definitive diagnosis.

Declaration of conflicting interests

The authors declared no conflicts of interest with respect to the authorship and/or publication of this article.

Funding

The authors received no financial support for the research and/or authorship of this article.

REFERENCES

- Gonzalez-Gay MA, Vazquez-Rodriguez TR, Lopez-Diaz MJ, Miranda-Filloy JA, Gonzalez-Juanatey C, Martin J, et al. Epidemiology of giant cell arteritis and polymyalgia rheumatica. Arthritis Rheum 2009;61:1454-61.
- Narváez J, Nolla-Solé JM, Narváez JA, Clavaguera MT, Valverde-García J, Roig-Escofet D. Musculoskeletal manifestations in polymyalgia rheumatica and temporal arteritis. Ann Rheum Dis 2001;60:1060-3.
- 3. Peracha J, Nath J, Ready A, Tahir S, Parekh K, Hodson J, et al. Risk of post-transplantation diabetes mellitus is greater in South Asian versus Caucasian kidney allograft recipients. Transpl Int 2016;29:727-39.
- 4. Weyand CM, Goronzy JJ. Clinical practice. Giant-cell arteritis and polymyalgia rheumatica. N Engl J Med

270 Arch Rheumatol

- 2014;371:50-7.
- 5. Hernández-Rodríguez J, Murgia G, Villar I, Campo E, Mackie SL, Chakrabarty A, et al. Description and Validation of Histological Patterns and Proposal of a Dynamic Model of Inflammatory Infiltration
- in Giant-cell Arteritis. Medicine (Baltimore) 2016;95:2368.
- 6. Hochberg MC, Silman AJ, Smolen JS, Weinblatt ME, Weisman MH. Rheumatology. 6th ed. Philadelphia: Elsevier; 2015. p. 1300-9.