

ORIGINAL ARTICLE

Early Diagnosis of Hip Joint Involvement of Ankylosing Spondylitis Using Magnetic Resonance Imaging in the Absence of Clinical and X-Ray Findings

Gökhan SÖKER¹, Bozkurt GÜLEK¹, Müge AYDIN TUFAN², Eda SÖKER³, Bayram KELLE⁴, Agah Bahadır ÖZTÜRK⁵

¹Department of Radiology, Adana Numune Training and Research Hospital, Adana, Turkey ²Department of Rheumatology, Adana Numune Training and Research Hospital, Adana, Turkey ³Department of Physical Medicine and Rehabilitation, Adana Numune Training and Research Hospital, Adana, Turkey ⁴Department of Physical Medicine and Rehabilitation, Medical Faculty of Çukurova University, Adana, Turkey ⁵Department of Family Medicine, Adana Numune Training and Research Hospital, Adana, Turkey

Objectives: This study aims to describe magnetic resonance imaging (MRI) findings of hip joint involvement in ankylosing spondylitis (AS) in the absence of clinical and X-ray signs.

Patients and methods: Between January 2012 and June 2012, 23 patients with AS without hip pain symptoms who were admitted to Adana Training and Research Hospital, Department of Physical Therapy and Rheumatology were included in the study. The control group consisted of 20 healthy individuals. All patients underwent MRI examination of both hips.

Results: Of 23 patients, 10 (43.4%) had a pathological finding in at least one of the two sides based on the MRI findings. Seven patients demonstrated unilateral, and three patients demonstrated asymmetrically bilateral involvements. Bone marrow edema was present in six out of the 46 hip joints (13%). Eleven hip joints (24%) showed synovial fluid. One patient had bone marrow edema together with a subchondral cyst, while another patient demonstrated a combination of bone marrow edema and tendinitis.

Conclusion: There may be hip joint involvement in AS patients even in the absence of clinical and X-ray signs. Early detection of bony abnormalities may prevent both the damage to the bone and the development of ankylosis.

Key words: Ankylosing spondylitis; early diagnosis; hip joint; magnetic resonance imaging.

Ankylosing spondylitis (AS) is an autoimmune disease characterized by chronic inflammation, erosions, and a tendency for bone ankylosis.^{1,2} The disease affects the sacroiliac joints and the spine with possible involvement of other joints, entheses, and extra-articular structures.³ The hip is a frequently affected site in AS. Hip involvement in AS is encountered in 25-33% of patients.⁴ Involvement of the hip in AS is associated with a substantial restriction of the body functions, because of the importance of the hip joint. Clinical trials and follow-ups of AS patients have demonstrated that involvement of the hip may seriously worsen prognosis of the disease.^{4,5} In the initial stage, AS cannot be shown by direct roentgenograms before irreversible structural changes take place. Due to its known advantages such as multiplanar imaging capabilities and excellent resolution, magnetic resonance imaging (MRI) is the method of choice for the evaluation of hip involvement in AS.^{5,6} The purpose of this study is to investigate the role of MRI in the diagnosis of hip joint involvement in patients with normal plain

Received: August 03, 2013 Accepted: November 29, 2013

Correspondence: Gökhan Söker, M.D. Adana Numune Eğitim ve Araştırma Hastanesi Radyoloji Kliniği, 01240 Yüreğir, Adana, Turkey.

Tel: +90 505 - 929 34 70 e-mail: gsoker@hotmail.com

©2014 Turkish League Against Rheumatism. All rights reserved.

radiographs and without hip pain. To the best of our knowledge, this present study is the first which investigates the very early findings of hip involvement in AS.

PATIENTS AND METHODS

This study was reviewed and approved by the Ethics Committee of Adana Training and Research Hospital. The principles of the Declaration of Helsinki were conducted. Written informed consents were obtained from all patients. Twenty-three patients (16 males and 7 females; mean age 35.9 ± 9.4) diagnosed with AS on the basis of the modified New York criteria were enrolled in the study. The study was planned as a cross-sectional case control work-up. Patients who presented at the Physical Therapy and Rheumatology Department of our hospital between January 2012 and June 2012 were enlisted in the study group. These patients had to comply with the inclusion criteria. A control group of 20 patients (14 males and 6 females, mean age 39.7 ± 12.3 years) was constructed from patients whose physical examinations and imaging and laboratory results were not consistent with AS. These patients had no rheumatological disease and no complaints of hip pain. On physical examination, no pain was noted during the range of motion and provocative tests. Patients with a disease duration of less than five years, patients with a history of local and systemic steroid and tissue necrosis factor blockers use for their diseases of less than five years were not included in the study. Patients were using NSAIDs, DMARDs or both. The consumption of disease modifying antirheumatic drugs (DMARDs) and/or nonsteroid antiinflammatory agents were not accepted as excluding criteria. Patients known to have tendinitis or bone marrow edema based on previous MR examinations were not included in the study. Other criteria for exclusion were as follows: ankylosis due to AS detected on conventional radiograms, osteoarthritis or other pathological findings diagnosed during conventional radiography, history of prior bony infection, pelvic surgery, brucellosis, reactive arthritis, salmonellosis, or other inflammatory diseases. Direct roentgenograms and MRI examinations of both hips in all patients both in the study and control groups performed. All radiological images were evaluated by a single radiologists who was blinded to information of patients. The MRI examinations were performed with a 1.5 Tesla MRI system (Gyroscan Intera, Philips Medical Systems, Netherlands). A vertebral coil was used for the examinations. The T_1 -weighted spin echo and T₂-weighted Spectral Attenuated Inversion Recovery (SPAIR) and Short-TI Inversion Recovery (STIR) sequences were used for the examinations, all of which were performed in the axial and coronal planes. The MRI parameters used in the studies were as follows: T₁-weighted spin echo axials [repetition time (TR): 500 ms, echo time (TE): 18 ms, matrix size: 280x374, field of view (FOV): 385 mm, slice thickness: 4 mm, minimum slice gap: 0 mm, scan time: 1.5 min]; T₂-weighted SPAIR axials (TR: 4864 ms, TE: 60 ms, matrix size: 224x186, FOV: 388 mm, slice thickness: 4 mm, minimum slice gap: 0 mm, scan time: 2.4 min); fat-suppressed STIR axials (TR: 3824 ms, TE: 20 ms, matrix size: 152x204, FOV: 403 mm, slice thickness: 4.4 mm, minimum slice gap: 0.88 mm, scan time: 4.2 min).

The main pathological findings of MRI were as follows: pathologically increased fluid in the joints, bone marrow edema, subchondral cysts, tendinitis, and soft tissue edema. Bone marrow areas, which demonstrated low signal intensities on the T_1 -weighted images, and high signal intensities on the T₂-weighted images, were evaluated as bone marrow edema.⁷ Sites of fluid collections at the subchondral regions, which showed high signal intensities both in the T₂-weighted and STIR sequences were evaluated as subchondral cysts.¹ A high signal intensity obtained at the T₂-weighted and STIR sequences in the coxofemoral joints exceeding 5 mm in thickness was noted as a pathologically increased fluid collection in the hip joints.⁸ Enthesitis was diagnosed when sites of ligamentous attachments to the bones demonstrated high signal intensities at the STIR sequences.¹ Tendinous thickenings together with increases in focal signal intensity on both the T_1 and T_2 -weighted sequences were evaluated as tendinitis.¹

The SPSS for Windows version 15.0 software program (SPSS Inc., Chicago, IL, USA) was used for statistical analyses of the

data. Categorical measurements were defined as numbers and percentages, whereas quantitative measurements were indicated as mean values and standard deviations (median, minimum, and maximum values, when necessary). The chi-square test was used for the comparison of categorical measurements of the patient and control groups. The T test was administered for comparison of the ages of the patient and control groups. The statistical criterion for significance was appointed as 0.05 in all tests.

RESULTS

No statistically significant difference was found between the two groups in terms of mean ages. Table 1 gives demographic and clinical properties of the patient group. In the patient group, a pathological condition in at least one of the two sides was detected on the MRI images in 10 of the 23 patients (43.4%). Bone marrow edema was present in six out of the 46 hip joints (13%). None of the patients had bilateral bone marrow edemas. Eleven hip joints (24%) demonstrated synovial fluid. Synovial fluids were bilateral in three (6%) of these patients. Among the 10 patients with a pathological finding based on the MRI images, seven (70%) demonstrated unilateral, while three (30%) demonstrated asymmetrically bilateral involvements. In the remaining 13 patients (56.5%), the MRI of the hip joints was normal. One of the 23 patients had bone marrow edema together with a subchondral cyst, while another patient demonstrated a combination of bone marrow edema and tendinitis. Edema was present in the gluteal muscles in three patients (13%), which was thought to be secondary to an impairment in walking. This edema was bilateral in two of

Table 1. Clinical and demographic features of patients			
	Mean±SD	Median	MinMax.
Age (years)	35.9±9.4	33	18-52
Disease duration (years)	8.3±1.44	8	6.5-12
BASDAI	3.25 ± 1.28	3.54	1.24-5.55
Visual analog scale	31.08±7.79	31	20-51
SD: Standard deviation; Min.: Minimum; Max.: Maximum; BASDAI: Bath Ankylosing Spondylitis Disease Activity Index.			

the patients. In the control group, 20 patients demonstrated no pathological MRI findings (Table 2). When the patients were evaluated according to the Bath Ankylosing Spondylitis Disease Activity Index (BASDAI) scorings, the following results were obtained: four of the six patients (66.7%) with BASDAI scores of four and over had unilateral or bilateral hip involvement, whereas only six of the 17 patients (35.3%) with BASDAI scores below four demonstrated unilateral involvement of the hip.

DISCUSSION

Hip involvement is one of the most frequently encountered signs of AS. Hip involvement is very important in the definition of prognosis of the disease, and it is also definitive in demonstrating the intensity of the disease, and alternatives of therapy. A number of studies have shown that hip involvement worsens the prognosis of the disease and impairs quality of life.⁹⁻¹² The real prevalance of hip involvement depends on the type of definition used to describe the involvement. Three definitions may be used for involvement of the hip joint in AS: clinical hip involvement, radiologic hip involvement, and end-stage hip disease. The hip joint is affected in some stages of the disease in

Table 2. Magnetic resonance imaging features of patients Groups Patient Control % % n n р Bone marow edema No 87 40 40 100 0.166 Yes 6 13 0 0 Synovial fluid 30 65 40 100 No 0.012 Yes 35 0 0 16 Tendinitis No 98 40 100 45 0.999 Yes 2 0 0 1 Subchondral cyst No 45 98 40 100 0.999 Yes 2 0 0 1 Gluteal muscle edema No 41 89 40 100 0.166 Yes 5 11 0 0

25-35% of all AS patients. The major risk factor is juvenile onset of the disease, which indicates an onset before the age of 16.⁴ Hip involvement in juvenile AS patients has been reported to be as high as 50%.¹³ In juvenile-onset cases, bilateral involvement in which one side is more affected is frequently encountered.¹³ In our study group, there was also bilateral synovial fluid and bone marrow edema in a patient who was 18 years old and who had been affected by the disease for four years. In the patient group, the rate of early signs of hip involvement was found as 43.4%. This was a little higher than the hip involvement rates reported in the literature.

The typical MRI findings of AS are enthesisitis and ankylosis. However, at the very early stage of the disease, synovitis and and subcortical bone marrow edema are important diagnostic features. A number of studies have shown that subchondral bone marrow edema developes as a result of inflammation in various sites such as the sacroiliac joints, femoral heads, and the shoulders.¹⁴⁻¹⁶ The sign of early involvement in AS is subcortical edema. Subcortical edema may be seen at the femoral head, symphisis pubis, and other sites of enthesis (Figure 1, 2). Histological studies have shown that the bone marrow edema in AS is in correlation with osteitis.¹⁷ The femoral head bone marrow edema in AS differs from the diffuse form seen in septic arthritis, and it is more focal, frequently encountered in tendinous and ligamentous insertion sites. A similar pattern was present in the cases of our study (Figure 3). In one study, it was reported that 23% of cases with juvenile AS demonstrated subcortical edema at the symphisis pubis.¹⁷ In our study, no bone marrow edema was encountered at the sites of the symphisis pubis of the patients. This fact

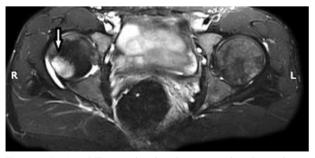

Figure 1. Axial T₂-weighted turbo spin-echo shows bone marrow edema at the right femur (arrow) and synovial fluid at the right hip joint.

may be due to the limited number of the patients enlisted in our study, and also to the difference in the patient age groups between our study and the study mentioned above.

The site of insertion of the tendons, ligaments, joint capsules, and the fascia is known as the enthesis.^{18,19} Involvement of these sites are defined as enthesopathy, while inflammatory conditions are more precisely referred to as enthesitis. Enthesitis is the major finding in spondyloarthropathies. Chronic alterations which take place in the process of enthesitis may be demonstrated by means of direct roentgenogaphy and computed tomography. On the other hand, early signs of the disease may be demonstrated by ultrasonography and MRI.¹⁸ While ultrasonography can only detect soft tissue alterations, MRI can also demonstrate intraosseous abnormalities.²⁰⁻²⁴ In our patient group, six patients (13%) had bone marrow edema. Three of these patients had bone marrow edema at the acetabulum, and the other three at the lateral aspects of the femoral heads and the tuberculum majus.

Synovitis is an important finding in the early involvement of the hip joint in AS, and it characterized by mild to moderate thickening of the synovial membrane and increased joint fluid on MRI.¹ In our study, eight patients (34.7%)

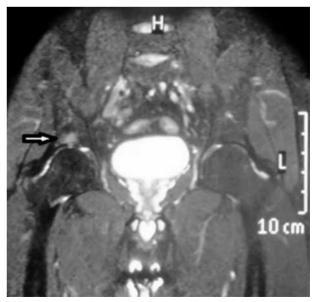

Figure 2. Coronal fat saturated T_2 -weighted image shows subchondral marrow edema at the right acetabulum (arrow).

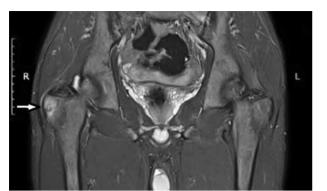

Figure 3. T₂-weighted coronal image demonstrates subcortical bone marrow edema at the right trochanter major (arrow).

showed unilateral synovial fluid (Figure 4). Three patients, on the other hand, demonstrated bilateral synovial fluid. These findings were found to be statistically significant when compared with those of the control group. No intravenous contrast agents were used in our study; but we think that the administration of gadolinium may contribute to the demonstration of the inflamed synovial membrane.

Patients with BASDAI scores of four and over in this study were found to demonstrate a higher rate of involvement of their hips by AS. This result clearly indicates the need to keep the disease process in strict control. Furthermore, another important outcome of the study was that 35.3% of those patients who were not defined as being actively affected by the disease also had involvement of one of their hips by AS. This is an important finding and it confirms our suggestion that AS patients with negative physical examination and conventional radiography findings must also ondergo an MRI evaluation at least for once, with the purpose of early detection of hip involvement. This is very important for the course of therapy of the disease.

In this study, the MRI findings of early stage hip involvement in AS were investigated in AS patients with no clinical findings of hip involvement and whose hip X-rays were within normal limits. The major limitation of our study was small sample size in the patient group. Magnetic resonance imaging is a non-invasive imaging modality with advantages of multiplanar imaging, together with a high spatial and contrast resolution capacity. Even the patients without

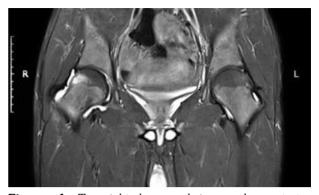

Figure 4. T_2 -weighted coronal image demonstrates synovial fluid at the right hip joint and bone marrow edema at the lateral side of femur head (arrow).

any clinical or X-ray sings may have hip joint involvement. Therefore, early detection of bony abnormalities may prevent both damage to the bone and the development of ankylosis.

Declaration of conflicting interests

The authors declared no conflicts of interest with respect to the authorship and/or publication of this article.

Funding

The authors received no financial support for the research and/or authorship of this article.

REFERENCES

- Erdem CZ, Sarikaya S, Erdem LO, Ozdolap S, Gundogdu S. MR imaging features of foot involvement in ankylosing spondylitis. Eur J Radiol 2005;53:110–9.
- Bodur H, Sivas F, Yilmaz O, Ozgocmen S, Gunaydın R, Kaya T, et al. Turkish league against rheumatism national recommendations for the management of ankylosing spondylitis. Arch Rheumatol 2011;26:173–86.
- Nas K, Cevik R, Bozkurt M, Gur A, Sarac AJ. Relationship between clinical findings, quality of life and functional disability related to disease activity in patients with ankylosing spondylitis. Arch Rheumatol 2011;26:29–37.
- Vander Cruyssen B, Muñoz-Gomariz E, Font P, Mulero J, de Vlam K, Boonen A, et al. Hip involvement in ankylosing spondylitis: epidemiology and risk factors associated with hip replacement surgery. Rheumatology (Oxford) 2010;49:73–81.
- Brophy S, Taylor G, Blake D, Calin A. The interrelationship between sex, susceptibility factors, and outcome in ankylosing spondylitis and its associated disorders including inflammatory bowel disease, psoriasis, and iritis. J Rheumatol 2003;30:2054–8.

- Tan AL, McGonagle D. Imaging of seronegative spondyloarthritis. Best Pract Res Clin Rheumatol 2008;22:1045–59.
- Karantanas AH. Acute bone marrow edema of the hip: role of MR imaging. Eur Radiol 2007;17:2225–36.
- Weber U, Pfirrmann CW, Kissling RO, Hodler J, Zanetti M. Whole body MR imaging in ankylosing spondylitis: a descriptive pilot study in patients with suspected early and active confirmed ankylosing spondylitis. BMC Musculoskelet Disord 2007;8:20.
- Sendur OF, Aydeniz A. Spondiloartropatilerin temel özellikleri ve ayırıcı tanı ve tedavisinin genel kriterleri. ADÜ Tıp Fakültesi Dergisi 2001;2:31–5.
- 10. Rudwaleit M. New approaches to diagnosis and classification of axial and peripheral spondyloarthritis. Curr Opin Rheumatol 2010;22:375–80.
- Doran MF, Brophy S, MacKay K, Taylor G, Calin A. Predictors of longterm outcome in ankylosing spondylitis. J Rheumatol 2003;30:316–20.
- 12.Amor B, Santos RS, Nahal R, Listrat V, Dougados M. Predictive factors for the longterm outcome of spondyloarthropathies. J Rheumatol 1994;21:1883–7.
- Rostom S, Amine B, Bensabbah R, Abouqal R, Hajjaj-Hassouni N. Hip involvement in juvenile idiopathic arthritis. Clin Rheumatol 2008;27:791-4.
- 14. Appel H, Kuhne M, Spiekermann S, Köhler D, Zacher J, Stein H, et al. Immunohistochemical analysis of hip arthritis in ankylosing spondylitis: evaluation of the bone-cartilage interface and subchondral bone marrow. Arthritis Rheum 2006;54:1805–13.
- 15. Maksymowych WP. Ankylosing spondylitis--at the interface of bone and cartilage. J Rheumatol

2000;27:2295-301.

- Ragab Y, Emad Y, Abou-Zeid A. Bone marrow edema syndromes of the hip: MRI features in different hip disorders. Clin Rheumatol 2008;27:475–82.
- Yilmaz MH, Ozbayrak M, Kasapcopur O, Kurugoglu S, Kanberoglu K. Pelvic MRI findings of juvenileonset ankylosing spondylitis. Clin Rheumatol 2010;29:1007–13.
- Eshed I, Bollow M, McGonagle DG, Tan AL, Althoff CE, Asbach P, et al. MRI of enthesitis of the appendicular skeleton in spondyloarthritis. Ann Rheum Dis 2007;66:1553–9.
- Falsetti P, Acciai C, Lenzi L, Frediani B. Ultrasound of enthesopathy in rheumatic diseases. Mod Rheumatol 2009;19:103–13.
- 20. D' Agostino MA, Palazzi C, Olivieri I. Entheseal involvement. Clin Exp Rheumatol 2009;27:S50–5.
- 21. McGonagle D, Marzo-Ortega H, O'Connor P, Gibbon W, Pease C, Reece R, et al. The role of biomechanical factors and HLA-B27 in magnetic resonance imaging-determined bone changes in plantar fascia enthesopathy. Arthritis Rheum 2002;46:489–93.
- 22.Braun J, Khan MA, Sieper J. Enthesitis and ankylosis in spondyloarthropathy: what is the target of the immune response? Ann Rheum Dis 2000;59:985–94.
- 23.Zinnuroğlu M, Kaya E. Modic changes and spondylodiscitis at multiple levels of the thoracolumbar spine in a patient with ankylosing spondylitis. J Back Musculoskelet Rehabil 2010;23:97–100.
- 24. Kumar R, Madewell JE. Rheumatoid and seronegative arthropathies of the foot. Radiol Clin North Am 1987;25:1263–88.